

Chapter 608 Neurologic Evaluation

Nina F. Schor

HISTORY

A detailed history is the cornerstone of neurologic assessment. Although parents may be the primary informants, most children older than 3-4 yr can contribute to their history and should be questioned. The history should begin with the chief complaint and its significance in the context of normal development (see Chpters 20-26 The latter step is critical because a 13 mo old who cannot walk may be normal, whereas a 4 yr old who cannot walk might have a serious neurologic condition.

Next, the history of the present illness should provide a chronologic outline of the patient's symptoms, with attention paid to location, quality, intensity, duration, associated features, and alleviating or exacerbating factors. It is essential to perform a review of systems, because abnormalities of the central ner vous system (CNS) o ften manifest with vague, nonfocal symptoms that may be misattributed to other organ systems (e.g., vomiting, constipation, urinary incontinence). A detailed history might suggest that vomiting is as a result of increased intracranial pressure (ICP) rather than gastritis or that constipation and urinary incontinence are caused by a sp inal cord tumor rather than behavioral stool withholding. In addition, a systemic illness may produce CNS manifestations, as do lupus erythematosus (seizures, psychosis, demyelination) or mitochondrial disorders (developmental delay, strokes, hypotonia).

Following the chief complaint and history of the present illness, the physician sho uld ob tain a complete b irth history, particularly if a congenital or perinatal disorder is suspected. The birth history should begin with a review of the pregnancy, including specific questions about common complications, such as pregnancy-induced hypertension, preeclampsia, gestational diabetes, vaginal bleeding, infections, and falls. It is important to quantify any cigarette, alcohol, or drug (prescription, herbal, illicit) use. Inquiring about fetal movement might provide clues to an underlying diagnosis, b ecause decreased or absent fetal activity can be associated with chromosomal a nomalies and CNS or neuro-muscular disorders. Finally, any abnormal ultrasound or amniocentesis results should be noted.

The mother's labor history should address the gestational age at birth and mode of delivery (spontaneous vaginal, vacuum- or forceps-assisted, cesarean section) and should comment on the presence or absence of fetal distress. If delivery was by cesarean section, it is essential to record the indication for surgery.

The birth w eight, length, and he ad cir cumference provide us eful information about the duration of a given problem, as well as insights into the u terine en vironment. P arents can usually provide a r eliable history of their child's p ostnatal course; ho wever, if the patient was resuscitated or had a complicated hospital stay, it is often helpful to obtain the hosp ital records. The physician should inquire about the infant's general well-being, feeding and sleeping patterns, and activity level and the nature of the infant's cry. If the infant had ja undice, it is important to determine b oth the degree of ja undice and how it was managed. Features of neurologic dysfunction at full term include inability to breathe spontaneously; poor, uncoordinated suck; or the need f or an inordinate amount of time to feed or a requirement for gavage feeding. Again, it is important to consider the developmental context, because all of these issues would be expected in premature infants, particularly those wi th a v ery lo w b irthweight. D ouble-checking the ne wborn screening results may provide a clue to abnormal neurologic manifestations in an infant.

A major component of the neurologic history is the developmental assessment (see Chapters 20-26 and 28). Careful evaluation of a child's social, cognitive, language, fine motor skills, and gross motor skills is required to distinguish normal development from either an isolated or a global (i.e., in two or more domains) developmental delay. A static abnormality in development from birth suggests a congenital, intrauterine, or perinatal cause, but a loss of skills (regression) over time strongly suggests an underlying degenerative disease of the CNS, such as a n inborn error of metabolism. The ability of parents to recall the precise timing of their child's developmental milestones is extremely variable. It is often helpful to request old photographs of the child or to review the baby book, where the milestones may have been dutifully recorded. In general, parents are a ware when their child has a de velopmental problem, and the physician should show appropriate concern. Table 608.1 outlines the upper limits of normal for attaining specific developmental milestones. Chapter 28 includes a comprehensive review of developmental screening tests and their interpretation.

Next, the family history must be reviewed. Most parents are cooperative in securing medical information about family members, particularly if it might have relevance for their child. The history should document the age and history of neurologic disease, including developmental delay, epilepsy, migra ine, str oke, and inher ited dis orders, for all first- and second-degree relatives. It is important to inquire directly about miscarriages or fetal deaths and to document the sex of the relevant embryo or fetus, as w ell as t he gestational age at the time o f demise. When available, the results of postmortem examinations should be obtained, because they can have a direct bearing on the patient's condition. The parents should be questioned about their ethnic backgrounds, because some genetic disorders occur more commonly within specific populations (e.g., Tay-Sachs disease in the Ashkenazi Jewish population). They should also be asked if there is any chance that they could be related to each other, because the incidence of metabolic and degenerative disorders of the CNS is incr eased significantly in c hildren of consanguineous marriages

The social history should detail the child's current living environment, as well as t he child's relationship with o ther fa mily mem bers. It is important to inquire about recent stressors, such as divorce, remarriage, birth of a sibling, or death of a loved one, because they can affect the child's behavior. If the child is in daycare or school, one should document the child's academic and social performance, paying particular attention to any abrupt changes. Academic performance can be assessed by asking about the child's latest report card, and peer relationships can be evaluated by having the child na me his or her b est friends. Any child who is unable to name at least two or three playmates might have abnormal social development. In some cases, discussions with the daycare worker or teacher provide useful ancillary data.

NEUROLOGIC EXAMINATION

The neurologic examination begins during the interview. Indirect observation of the child's appearance and movements can yield valuable information about the presence of an underlying disorder. For instance, it may be obvious that the child has d ysmorphic facies, a n un usual posture, or an abnormality of motor function manifested by a hemiparesis or gait disturbance. The child's behavior while playing and interacting with his or her parents may also be telling. A normal child usually plays independently early in the visit but then engages in the interview process. A c hild wi th attention-deficit/hyperactivity dis order mig ht disp lay impulsive behavior in the examining room, and a child with neurologic impairment might exhibit complete lack of awareness of the environment. Finally, note should be made of any unusual odors about the patient,

Table 608.1	Screening Scheme for Developmental Delay: Upper Range				
AGE (mo)	GROSS MOTOR	FINE MOTOR	SOCIAL SKILLS	LANGUAGE	
3	Supports weight on forearms	Opens hands spontaneously	Smiles appropriately	Coos, laughs	
6	Sits momentarily	Transfers objects	Shows likes and dislikes	Babbles	
9	Pulls to stand	Pincer grasp	Plays pat-a-cake, peek-a-boo	Imitates sounds	
12	Walks with 1 hand held	Releases an object on command	Comes when called	1-2 meaningful words	
18	Walks upstairs with assistance	Feeds self from a spoon	Mimics actions of others	At least 6 words	
24	Runs	Builds a tower of 6 blocks	Plays with others	2- to 3-word sentences	

because some metabolic disorders produce characteristic scents (e.g., the musty smell of phenylketonuria or the sweaty feet smell of isovaleric acidemia). If such an odor is present, it is important to determine whether it is persistent or transient, occurring only with illnesses.

The exa mination should be conducted in a no nthreatening, childfriendly setting. The child should be allowed to sit where the child is most comfortable, whether it be on a parent's lap or on the floor of the examination r oom. The p hysician should a pproach the child slowly, reserving any invasive, painful, or dis comforting tests for the end o f the examination (e.g., measurement of head circumference, gag reflex). In the end, the more that the examination seems like a game, the more the child will co operate. B ecause t he neur ologic exa mination of a n infant requires a somewhat modified approach from that of an older child, these two groups are considered separately (see Chapters 21, 22, and 113 vs Chpters 23-26).

Mental State

Age aside, the neurologic examination should include an assessment of the patient's mental state in terms of both the level of arousal and the interaction with the environment. Premature infants born at < 28 wk of gestation do not have consistent periods of alertness, whereas slightly older infa nts a rouse f rom sleep w ith gentle p hysical s timulation. Sleep–wake patterns are well developed at term. Because the level of alertness of a neonate depends on many factors, including the time of the last feeding, room temperature, and gestational age, serial examinations are critical when evaluating for changes in neurologic function. An older child's mental state can be assessed by watching the child play. Having the child tell a story, draw a picture, or complete a puzzle can also be helpful in assessing cognitive function. Memory can be evaluated informally as pa tients recount their p ersonal information, a s well as more formally by asking them to register and recall three objects or perform a digit span.

Head

Correct measurement of the **head circumference** is important. It should be performed at every visit for patients younger than 3 yr and should be recorded on a suitable head growth chart. To measure, a nondistensible plastic measuring tape is placed over the mid-forehead and extended circumferentially to include the most prominent portion of the occiput. If the pa tient's he ad circumference is a bnormal, it is im portant t o document the head circumferences of the parents and siblings. Errors in the measurement of a newborn skull are common due to scalp edema, overriding sutures, and the presence of cephalohematomas. The average rate of head growth in a healthy premature infant is 0.5 cm in the first 2 wk, 0.75 cm in the 3rd wk, and 1.0 cm in the 4th wk and every week thereafter until the 40th wk of development. The head circumference of an average term infant measures 34-35 cm at birth, 44 cm at 6 mo, and 47 cm at 1 yr of age (see Chapters 21 and 22).

If the brain is not growing, the skull will not grow; therefore, a small head frequently reflects a small brain, or **microcephaly**. Microcephaly may develop in u tero or postnatally and may, for example, be related to intrauterine infection or drug exposure or to perinatal or postnatal injury. Conversely, a large head may be associated with a large brain, or **macrocephaly**, w hich is most commonly fa milial b ut may be from a dist urbance of growth, neurocutaneous disorder (e.g., neuro-

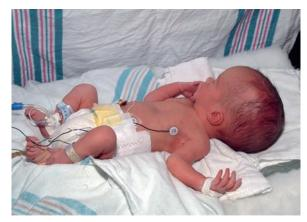

Fig. 608.1 Congenital hydrocephalus. Note the enlarged cranium and prominent scalp veins.

fibromatosis), chromosomal defect (e.g., Klinefelter syndrome), or storage disorder. Al ternatively, the he ad size may be increased secondary to hydrocephalus (Fig. 608.1) or chronic sub dural hemorrhages. In the latter case, the skull tends to assume a square or box-like shape, because the long-standing presence of fluid in the subdural space causes enlargement of the middle fossa.

The shape of the head should be documented carefully. Plagiocephaly, or flattening of the sk ull, can be seen in no rmal infants but may be particularly prominent in hypotonic or weak infants, who are less mobile. A variety of abnormal head shapes can be seen when cranial sutures fuse prematurely, as in the various forms of inherited **craniosynostosis** (see Chapter 609.12).

An infant has two fontanels at birth: a diamond-shaped anterior fontanel at the junction of the frontal and parietal bones that is open at birth, and a triangular posterior fontanel at the junction of the parietal and occipital bones that can admit the tip of a finger or may be closed at birth. If the posterior fontanel is open at birth, it should close over the ensuing 6-8 wk; its persistence suggests underlying hydrocephalus or congenital hypothyroidism. The anterior fontanel varies greatly in size, but it usually measures approximately 2×2 cm. The average time of closure is 18 mo, but the fontanel can close normally as early as 9 mo. A very small or absent anterior fontanel at birth might indicate craniosynostosis or microcephaly, whereas a very large fontanel can signify a variety of problems. The fontanel is normally slightly depressed and pulsatile and is best evaluated by holding the infant upright while the infant is asleep or feeding. A bulging fontanel is a potential indicator of increased ICP, but vigorous crying can cause a protuberant fontanel in a normal infant.

Inspection of the he ad should include observation of the venous pattern, because increased ICP and thrombosis of the superior sagittal sinus can produce marked venous distention. Dysmorphic facial features can indica te a neur odevelopmental a berration. L ikewise, c utaneous abnormalities, such as cutis aplasia or abnormal hair whorls, can suggest an underlying brain malformation or genetic disorder. Palpation of a newborn's skull characteristically reveals **molding** of the skull accompanied by **overriding sutures**—a result of the pressures exerted on t he sk ull during its descent through the p elvis. M arked overriding of the sutures beyond the early neonatal period is cause for alarm, because it suggests an underlying brain abnormality. Palpation additionally might reveal b ony bridges b etween su tures (**craniosynostosis**), cranial defects, or, in p remature infants, softening of the parietal bones (**craniotabes**).

Auscultation of the skull is an important adjunct to the neurologic examination. **Cranial bruits** may be noted over the anterior fontanel, temporal region, or orbits, and are best heard using the diaphragm of the stethoscope. Soft symmetric bruits may be dis covered in no rmal children younger than 4 yr of age or in association with a febrile illness. Demonstration of a loud or localized bruit is usually significant and warrants further investigation, because it may be associated with severe anemia, increased ICP, or arteriovenous malformations of the middle cerebral artery or vein of Galen. It is im portant to exclude murmurs arising from the heart or great vessels, because they may be transmitted to the cranium.

Cranial Nerves

Olfactory Nerve (Cranial Nerve I)

Anosmia, or loss of smell, most commonly occurs as a transient abnormality in association with an upper respiratory tract infection or allergies. Permanent causes of anosmia include head trauma with damage to the ethmoid bone or shearing of the olfactory nerve fibers as they cross the cribriform plate, tumors of the frontal lobe, intranasal drug use, and exp osure t ot oxins (acr ylates, met hacrylates, cadmi um). Occasionally, a child who recovers from purulent meningitis or develops hydrocephalus has a diminished sense of smell. R arely, a nosmia is congenital, in which case it can occur as an isolated deficit or as part of Kallmann syndrome, a fa milial disorder characterized by hypogonadotropic hypogonadism and congenital a nosmia. Al though not a routine component of the examination, smell can be tested reliably as early as the 32nd wk of gestation by presenting a stimulus and observing for an alerting response or withdrawal, or both. Care should be taken to use appropriate stimuli, such as coffee or peppermint, as o pposed to strongly aromatic substances (e.g., ammonia inhalants) that stimulate the tr igeminal ner ve. E ach nostr il sho uld b e t ested indi vidually b y pinching shut the opposite side.

Optic Nerve (Cranial Nerve II; see also Part XXVIII)

Assessment of the optic disc and retina (see Chapters 637, 648, and 649) is a critical component of the neurologic examination. Although the retina is b est visualized by dilating the pupil, most physicians do not have ready access to mydriatic agents at the bedside; therefore, it may be necessary to consult an ophthalmologist in some cases. Mydriatics should not be administered to patients whose pupillary responses are being followed as a marker for impending cerebral herniation or to patients with glaucoma or cataracts. When mydriatics are used, both eyes should be dilated, because unilateral papillary fixation and dilation can cause confusion and worry in later examiners unaware of the pharmacologic intervention. Examination of an infant's retina may be facili tated by providing a nipple or soother and by turning the head to one side. The physician gently strokes the patient to maintain arousal while examining the closer eye. An older child should be placed in the parent's lap and should be distracted by bright objects or toys. The color of the optic nerve is salmon-pink in a child but may be gray-white in a ne wborn, particularly if the newborn has fair coloring. This normal finding can cause confusion and can lead to the improper diagnosis of optic atrophy.

Disc edema r efers to swelling of the optic disc, and **papilledema** specifically refers to swelling that is secondary to increased ICP. Papilledema rarely occurs in infancy because the skull sutures can separate to accommodate the expanding brain. In older children, papilledema may be graded according to the Frisen scale (Fig. 608.2). Disc edema must be differentiated from **papillitis**, or inflammation of the optic

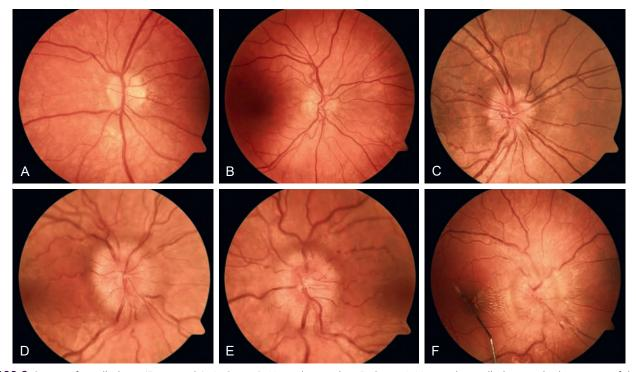

Fig. 608.2 Stages of papilledema (Frisen scale). A, Stage 0: Normal optic disc. B, Stage 1: Very early papilledema with obscuration of the nasal border of the disc only, without elevation of the disc borders. C, Stage 2: Early papilledema showing obscuration of all borders, elevation of the nasal border, and a complete peripapillary halo. D, Stage 3: Moderate papilledema with elevation of all borders, increased diameter of the optic nerve head, obscuration of twe nerve head and total obscuration a segment of a major blood vessel on the disc. F, Stage 5: Severe papilledema with obscuration of all vessels and obliteration of the optic cup. Note also the nerve fiber layer hemorrhages and macular exudate. (A-C courtesy Dr. Deborah Friedman; D-F courtesy Flaum Eye Institute, University of Rochester.)

nerve. Both conditions manifest with enlargement of the blind spot, but visual acuity and color vision tend to be spared in early papilledema in contrast to what occurs in optic neuritis.

Retinal hemorrhages occur in 30–40% of all full-term newborn infants. The hemorrhages are more common after vaginal delivery than after cesarean s ection a nd a re no t ass ociated with b irth in jury o r with neurologic complications. They disappear spontaneously by 1-2 wk of age. The presence of retinal hemorrhages beyond the early neonatal period should raise a concern for nonaccidental trauma.

Vision

A full description of the age-appropriate evaluation of vision can be found in Chapter 637. Evaluation of vision in t he premature infant presents unique challenges. At 28 wk of corrected gestational age, a premature infant blinks in response to a bright light, and at 32 wk, the infant maintains eye closure until the light source is removed. The pupil reacts to light by 29-32 wk of corrected gestational age; however, the pupillary response is often difficult to evaluate, because premature infants resist eye opening and have poorly pigmented irises. A normal 37-wk infant turns the head and eyes toward a soft light, and a term infant is able to fix on and follow a target, such as the examiner's face.

Oculomotor (Cranial Nerve III), Trochlear (Cranial Nerve IV), and Abducens (Cranial Nerve VI) Nerves

The globe is moved by six extrao cular muscles, which are innervated by the oculomotor, trochlear, and abducens nerves. These muscles and nerves can be assessed by having the patient follow an interesting toy or the exa miner's finger in the six cardinal directions of gaze. The physician observes the range and nature (conjugate vs disconjugate, smooth vs choppy or saccadic) of the eye movements, particularly noting the presence and direction of any abnormal eye movements. Premature infants older than 25 wk of gestational age and comatose patients can be evaluated using the oculocephalic (doll's eye) maneuver, in w hich the patient's head is q uickly rotated to e voke reflex eye movements. If the brainstem is intact, rotating the patient's head to the right causes the eyes to move to the left and vice versa. Similarly, rapid flexion and extension of the head elicits vertical eye movement.

Disconjugate gaze can result f rom extraocular muscle weakness; cranial nerve (CN) III, IV, or VI palsies; or brainstem lesions that disrupt the medial longitudinal fasciculus. Infants who are younger than 2 mo can have a slightly disconjugate gaze at rest, with one eye horizontally displaced from the other by 1 or 2 mm (**strabismus**). Vertical displacement of the eyes requires investigation because it can indicate trochlear nerve (CN IV) palsy or **skew deviation** (supranuclear ocular malalignment that is often associated with lesions of the posterior fossa). Strabismus is discussed further in Chapter 641.

The oculomotor nerve innervates the superior, inferior, and medial recti, as well as the inferior oblique and levator palpebrae superioris muscles. C omplete pa ralysis of t he o culomotor ner ve ca uses p tosis, dilation of the pupil, displacement of the eye outward and downward, and impairment of adduction and elevation. The trochlear nerve supplies the superior ob lique muscle, which dep resses and in torts the globe during activities such as reading and walking downstairs. Patients with an isolated paralysis of the trochlear nerve often have a compensatory head tilt a way from the affected side, which helps to a lleviate their diplopia. The abducens nerve innervates the lateral rectus muscle; its paralysis causes medial deviation of the eye with an inability to abduct beyond the midline. Patients with increased ICP often respond positively when questioned about double vision (diplopia) and exhibit incomplete abduction of the eyes on lateral gaze as a r esult of partial palsies of nerve VI. This false-localizing sign o ccurs because CN VI has a long intracranial course, making it particularly susceptible to being stretched. Internuclear ophthalmoplegia, caused by a lesion in the medial longitudinal fasciculus of the brainstem, which functionally serves the conjugate gaze by connecting CN VI on one side to CN III on the other, results in paralysis of the medial rectus function in the adducting eye and nystagmus in the abducting eye.

When there is a subtle eye movement abnormality, the **red glass test** may be helpful in localizing the lesion. To perform this test, a red glass

is placed over one of the patient's eyes and the patient is instructed to follow a white light in all directions of gaze. The child sees one red/ white light in the direction of normal muscle function but notes a separation of the red and white images that is greatest in the plane of action of the affected muscle.

In addition to gaze palsies, the examiner might encounter a variety of adventitious movements. Nystagmus is an involuntary, rapid movement of the eye that may be subclassified as being pendular, in which the two phases have equal amplitude and velocity, or jerk, in which there is a fast and a slow phase. Jerk nystagmus can be further characterized by the direction of its fast phase, which may be left-, right-, up-, or downbeating; rotatory; or mixed. Many patients have a few beats of nystagmus with extreme lateral gaze (end-gaze nystagmus), which is of n o c onsequence. P athologic h orizontal n ystagmus i s m ost o ften congenital, drug-induced (e.g., alcohol, anticonvulsants), or a result of vestibular system dysfunction. By contrast, vertical nystagmus is often associated with structural abnormalities of the brainstem and cerebellum. Ocular bobbing is c haracterized by a do wnward jerk f ollowed by a slow drift back to primary position and is associated with pontine lesions. Opsoclonus des cribes in voluntary, c haotic, co njugate os cillations o f the eyes, which are often seen in the setting of neuroblastoma or viral infection.

Trigeminal Nerve (Cranial Nerve V)

The three divisions of t he trigeminal nerve—ophthalmic, maxillary, and mandibular—convey information about facial protopathic (pain, temperature) and epicritic (vibration, proprioception) sensation. Each modality should be tested and compared with the contralateral side. In patients who are unco operative or comatose, the integrity of the trigeminal nerve can be assessed by the corneal reflex, elicited by touching the cornea with a small pledget of cotton and observing for symmetric eye closure, and nasal tickle, obtained by stimulating the nasal passage with a cotton swab and observing for symmetric grimace. An absent reflex may be because of a sensory defect (trigeminal nerve) or a motor deficit (facial ner ve). The motor division of the trigeminal nerve can be tested by examining the masseter, pterygoid, and temporalis muscles during mastication, as well as by evaluation of the jaw jerk.

Facial Nerve (Cranial Nerve VII)

The facial ner ve is a p redominantly motor ner ve that inner vates the muscles of facial exp ression, the buccinator, platysma, stapedius, and stylohyoid muscles and the posterior belly of the digastric muscle. It also has a s eparate division, called the chorda tympani, that contains sensory, special sensory (taste), and parasympathetic fibers. Because the portion of the facial nucleus that innervates the upper face receives bilateral cortical in put, lesions of the motor cortex or corticobulbar tract have little effect on upper face strength. Rather, such lesions manifest with flattening of the contralateral nasolabial fold or drooping of the corner of the mouth. Conversely, lower motor neuron or facial ner ve lesions tend to involve upper and lower facial muscles equally. Facial strength can be evaluated by observing the patient's spontaneous movements and by asking the patient to mimic a series of facial movements (e.g., smiling, raising the eyebrows, inflating the cheeks). A facial nerve palsy may be congenital; idiopathic (Bell palsy); or secondary to trauma, demyelination (G uillain-Barré syndr ome), inf ection (L yme dis ease, herpes simplex vir us, HIV), granulomatous disease, neoplasm, or meningeal inflammation or infiltration. Facial nerve lesions that are proximal to the junction with the chorda tym pani will r esult in a n inability to taste substances with the anterior two thirds of the tongue. If necessary, taste can be tested by placing a solution of saline or glucose on one side of the extended tongue. Normal children can identify the test substance in < 10 sec. Other findings that may be associated with facial nerve palsy include hyperacusis, resulting from stapedius muscle involvement, and impaired tearing.

Vestibulocochlear Nerve (Cranial Nerve VIII)

The vestibulocochlear nerve has two components within a single trunk: the vestibular nerve, which innervates the semicircular canals of the inner ear and is involved with equilibrium, coordination, and orientation in space, and the cochlear nerve, which innervates the cochlea and subserves hearing.

Dysfunction of the vestibular system results in vertigo, the sensation of en vironmental motion. On exa mination, patients with vestibular nerve dysfunction typically have nystagmus, in which the fast component is directed away from the affected nerve. With their arms outstretched and eyes closed, their limbs tend to drift toward the injured side. Likewise, if they march in p lace, they slowly pivot toward the lesion (Fukuda stepping test). On Romberg and tandem gait testing, they tend to fall toward the abnormal ear. Vestibular function can be further evaluated with caloric testing. Before testing, the tympanic membrane should be visualized to ensure that it is intact and unobstructed. In an obtunded or comatose patient, 30-50 mL of ice water is then delivered by syringe into the external a uditory canal with the p atient's h ead e levated 30 degrees. If the brainstem is intact, the eyes deviate toward the irrigated side. A m uch smaller quantity of ice wa ter (2 mL) is us ed in a wake, alert patients to avoid inducing nausea. In normal subjects, introduction of ice wa ter p roduces e ye de viation t oward t he stim ulated la byrinth followed by nystagmus with the fast component away from the stimulated labyrinth.

Because he aring is in tegral to no rmal la nguage de velopment, the physician sho uld inq uire dir ectly a bout he aring p roblems. P arents' concern is often a reliable indicator of hearing impairment and warrants a formal audiologic assessment with either audiometry or brainstem auditory evoked potential testing (see Chapter 655). Even in the absence of parents' concern, certain children warrant formal testing within the first month of life, including those with a family history of early-life or syndromic deafness or a personal history of prematurity, severe asphyxia, exposure to ototoxic drugs, hyperbilirubinemia, congenital anomalies of t he he ad o r nec k, bac terial menin gitis, a nd co ngenital T ORCH (toxoplasmosis, other infections, rubella, cytomegalovirus, herpes simplex virus) infections. For all other infants and children, a simple bedside assessment of hearing is usually sufficient. Newborns might have subtle responses to auditory stimuli, such as changes in breathing, cessation of movement, or opening of the eyes and/or mouth. If the same stimulus is presented repeatedly, normal neonates cease to respond, a phenomenon known as habituation. By 3-4 mo of age, infants begin to orient to the source of s ound. Hearing-impaired t oddlers a re visuall y aler t a nd appropriately responsive to physical stimuli but might have more frequent temper tantrums and abnormal speech and language development.

Glossopharyngeal Nerve (Cranial Nerve IX)

The glossopharyngeal nerve conveys motor fibers to the stylopharyngeus muscle; general sensory fibers from the posterior third of the tongue, pharynx, tonsil, internal surface of the tympanic membrane, and skin of the ext ernal e ar; sp ecial s ensory (t aste) fibers from the posterior third of the tongue; parasympathetic fibers to the parotid gland; and general vis ceral s ensory fibers from the carotid b odies. The ner ve is tested by stimulating one side of the lateral oropharynx or soft palate with a tongue blade and observing for symmetric elevation of the palate (gag reflex). An isolated lesion of CN IX is rare because it runs in close proximity to CN X. Potential causes of injury and/or dysfunction include birth trauma, ischemia, mass lesions, motor neuron disease, retropharyngeal abscess, and Guillain-Barré syndrome.

Vagus Nerve (Cranial Nerve X)

The vagus ner ve has t en t erminal b ranches: menin geal, a uricular, pharyngeal, carotid body, superior laryngeal, recurrent laryngeal, cardiac, pulmonary, esophageal, and gastrointestinal. The pharyngeal, superior laryngeal, and recurrent laryngeal branches contain motor fibers that innervate all of the muscles of the pharynx and larynx, with the exception of the stylopharyngeus (CN IX) and tensor veli palatini (CN V) muscles. Thus, unilateral in jury of t he vagus ner ve results in w eakness of the ipsilateral soft palate and a hoarse voice; bilateral lesions can produce respiratory distress as a result of vocal cord paralysis, as well as nas al regurgitation of fluids, pooling of secretions, and an immobile, low-lying soft pala te. Isolated lesions to the vagus ner ve may be a complication of t horacotomies o r may b e s een in neo nates with typ e II Chia ri malformations. If such a lesion is suspected, it is important to visualize

the v ocal co rds. I n addi tion t o mo tor information, t he vagus ner ve carries somatic afferents from the pharynx, larynx, ear canal, external surface of the tympanic membrane, and meninges of the posterior fossa; visceral afferents; taste fibers from the posterior pharynx; and preganglionic parasympathetics.

Accessory Nerve (Cranial Nerve XI)

The access ory ner ve inner vates the st ernocleidomastoid (SCM) a nd trapezius muscles. The left SCM acts to turn the head to the right side and vice versa; acting together, the SCMs flex the neck. The trapezius acts to elevate the shoulder. Lesions to the accessory nerve result in atrophy and paralysis of the ipsilateral SCM a nd trapezius muscles, with r esultant dep ression of t he shoulder. B ecause s everal cer vical muscles are involved in head rotation, unilateral SCM paresis might not b e evident unless the patient is ask ed to rotate the head against resistance. Skull base fractures or lesions, motor neuron disease, myotonic d ystrophy, and m yasthenia gravis commonly p roduce a trophy and weakness of these muscles; congenital torticollis is associated with SCM hypertrophy.

Hypoglossal Nerve (Cranial Nerve XII)

The hypoglossal nerve innervates the tongue. Examination of the tongue includes assessment of its bulk and strength, as well as observation for adventitious movements. Malfunction of the hypoglossal nucleus or nerve produces atrophy, weakness, and fasciculations of the tongue. If the injury is unilateral, the tongue deviates toward the side of the injury; if it is bilateral, tongue protrusion is not possible and the patient can have difficulty swallowing (**dysphagia**). Werdnig-Hoffmann disease (infantile spinal muscular atrophy, or spinal muscular atrophy type 1) and congenital a nomalies in the region of the foramen magnum are the principal causes of hypoglossal nerve dysfunction.

Motor Examination

The motor examination includes assessment of muscle bulk, tone, and strength, as well as observation for involuntary movements that might indicate central or peripheral nervous system pathology.

Bulk

Decreased muscle bulk (**atrophy**) may be secondary to disus e or to diseases of the lower motor neuron, nerve root, peripheral nerve, or muscle. In most cases, neurogenic atrophy is more severe than myogenic atrophy. Increased muscle bulk (**hypertrophy**) is usuall y physiologic (e.g., body builders). **Pseudohypertrophy** refers to muscle tissue that has been replaced by fat and connective tissue, giving it a bulky appearance with a paradoxical reduction in strength, as in Duchenne muscular dystrophy.

Tone

Muscle tone, which is generated by an unconscious, continuous, partial contraction of muscle, creates resistance to passive movement of a joint. Tone varies greatly based on a patient's age and state. At 28 wk of gestation, all f our extremities are extended and there is little resistance to passive movement. Flex or t one is visib le in t he lower extremities at 32 wk and is palpable in the upper extremities at 36 wk; a normal term infant's posture is characterized by flexion of all four extremities.

There are three key tests for assessing postural tone in neonates: the traction response, vertical suspension, and horizontal suspension (Fig. 608.3; see Chapters 113 and 120). To evaluate the **traction response**, the physician grasps the infant's hands and gently pulls the infant to a sitting p osition. N ormally, the infa nt's he ad lags slig htly b ehind the infant's body and then falls forward upon reaching the sitting position. To test **vertical suspension**, the physician holds the infant by the axillae without gripping the thorax. The infant should remain suspended with the infant's lower extremities held in flexion; a hypotonic infant will slip through the physician's hands. With **horizontal suspension**, the physician holds the infant's abdomen. The head should rise and the limbs should flex, but a hypotonic infant will drape over the physician's hand, forming a U shape. Assessing tone in the extremities is accomplished by observing the infant's resting

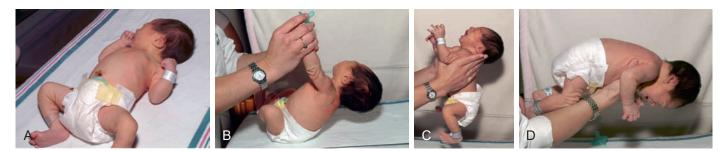

Fig. 608.3 Normal tone in a full-term neonate. A, Flexed resting posture. B, Traction response. C, Vertical suspension. D, Horizontal suspension.



Fig. 608.4 Opisthotonos in a brain-injured infant.

position and passively manipulating the infant's limbs. When the upper extremity of a normal term infant is pulled gently across the chest, the elbow does not quite reach the mid-sternum (scarf sign), whereas the elbow of a h ypotonic infant ext ends b eyond the midline with e ase. Measurement of the **popliteal angle** is a useful method for documenting tone in the lower extremities. The examiner flexes the hip and extends the knee. Normal term infants allow extension of the knee to approximately 80 degrees. Similarly, tone can be evaluated by flexing the hip and knee t o 90 degrees and then internally rotating the leg, in w hich case the heel should not pass the umbilicus.

Abnormalities of t one inc lude spastici ty, r igidity, a nd h ypotonia. (Paratonia, which is rarely seen in the pediatric population, is not discussed here.) Spasticity is characterized by an initial resistance to passive movement, followed by a sudden r elease, r eferred to as t he clasp-knife phenomenon. Because spasticity results from upper motor neuron dysfunction, it disproportionately affects the upper-extremity flexors and lower-extremity extensors and tends to occur in conjunction with disus e a trophy, h yperactive deep t endon r eflexes, and ext ensor plantar r eflexes (Babinski sign). I n infa nts, spastici ty o f t he lo wer extremities results in s cissoring of the legs u pon vertical suspension. Older c hildren can p resent with p rolonged commando cra wling o r toe-walking. Rigidity, seen with lesions of the basal ganglia, is characterized by resistance to passive movement that is equal in the flexors and extensors regardless of the velocity of movement (lead pipe). Patients with either spasticity or rigidity might exhibit opisthotonos, defined as s evere h yperextension of t he sp ine ca used b y h ypertonia of t he paraspinal muscles (Fig. 608.4), although similar posturing can be seen in patients with Sandifer syndrome (gastroesophageal reflux or hiatal hernia associated with torsional dystonia). Hypotonia refers to abnormally diminished tone and is the most common abnormality of tone in neurologically compromised neonates. A hypotonic infant is floppy and often assumes a f rog-leg p osture a t rest. H ypotonia ca n r eflect pathology of the cerebral hemispheres, cerebellum, spinal cord, anterior horn cell, peripheral nerve, neuromuscular junction, or muscle.

Strength

Older children are usually able to cooperate with formal strength testing, in which case muscle power is graded on a scale of 0-5 as follows: 0 = no contraction; 1 = flicker or trace of contraction; 2 = active movement with gravity eliminated; 3 = active movement against gravity; 4 = active movement against gravity and resistance; 5 = normal power. An examination of muscle power should include all muscle groups, including the neck flexors and extensors and the muscles of respiration. It is important not only to assess individual muscle groups, but also to determine the pattern of w eakness (i.e., proximal vs dist al; s egmental vs r egional). Testing for **pronator drift** can be helpful in lo calizing the lesion in a patient with weakness. This test is accomplished by having the patient extend his o r her a rms a way f rom t he b ody with t he palm s facin g upward and the eyes closed. *Together, pronation and downward drift of an arm indicate a lesion of the contralateral corticospinal tract.*

Because infants and y oung children a re not a ble to participate in formal strength testing, they are best assessed with functional measures. Proximal and distal strength of the upper extremities can be tested by having the child reach overhead for a t oy and by watching the child manipulate small objects. In infants younger than 2 mo, the physician can also take advantage of the palmar grasp r eflex in ass essing distal power and the Moro reflex in ass essing proximal power. Infants with decreased strength in t he lower extremities tend to have diminished spontaneous activity in their legs and are unable to support their body weight when held upright. Older children may have difficulty climbing or des cending steps, jumping, or hopping. They might also use their hands to climb up their legs when asked to rise from a prone position, a maneuver called **Gowers sign** (Fig.608.5).

Involuntary Movements

Patients with lower motor neuron or peripheral nervous system lesions might have **fasciculations**, which are small, involuntary muscle contractions that result from the spontaneous discharge of a single motor unit and create the illusion of a bag of worms under the skin. Because most infants have abundant body fat, muscle fasciculations are best observed in the tongue in this age-group.

Most other involuntary movements, including tics, dystonia, chorea, and athetosis, stem from disorders of the basal ganglia. Tremor seems to be an exception, as it is thought to be mediated by cerebellothalamocortical pathways. Further detail on the individual movement disorders is provided in Chapter 615.

Sensory Examination

The sensory examination is difficult to perform on an infant or uncooperative child and has a relatively low yield in terms of the information that it provides. A gross assessment of sensory function can be achieved by distracting the patient with an interesting toy and then touching the patient with a cotton swab in different locations. Normal infants and children indicate an awareness of the stimulus by crying, withdrawing the extremity, or pausing briefly; however, with repeated testing, they lose interest in the stimulus and begin to ignore the examiner. It is critical, therefore, that any areas of concern are tested efficiently and, if necessary, reexamined at an appropriate time.

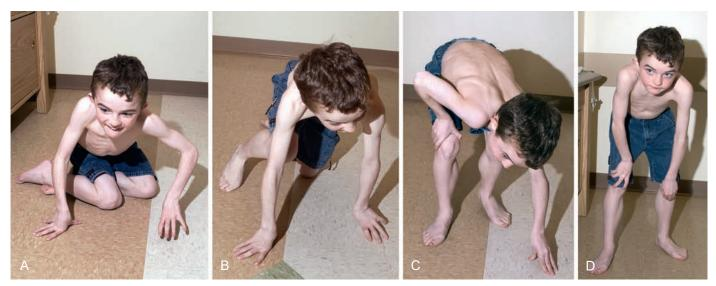

Fig. 608.5 A-D, Gowers sign in a boy with hip girdle weakness because of Duchenne muscular dystrophy. When asked to rise from a prone position, the patient uses his hands to walk up his legs to compensate for proximal lower extremity weakness.

Table 608.2	Timing of Selected Primitive Reflexes				
REFLEX	ONSET	FULLY DEVELOPED	DURATION		
Palmar grasp	28 wk gestation	32 wk gestation	2-3 mo postnatal		
Rooting	32 wk gestation	36 wk gestation	Less prominent after 1 mo postnatal		
Moro	28-32 wk gestation	37 wk gestation	5-6 mo postnatal		
Tonic neck	35 wk gestation	1 mo postnatal	6-7 mo postnatal		
Parachute	7-8 mo postnatal	10-11 mo postnatal	Remains throughout life		

Fortunately, isolated disorders of the sensory system are less common in the very young pediatric population than in the adult population, so detailed sensory testing is rarely warranted. Furthermore, most patients who are old enough to voice a sensory complaint are also old enough to cooperate with formal testing of light touch, p ain, temperature, vibration, proprioception, and corticosensation (e.g., stereognosis, 2-point discrimination, extinction to double simultaneous stimulation). A notable exception is when the physician susp ects a sp inal cord lesion in a n infant or young child and needs t o identify a s ensory level. In such situations, observation might suggest a difference in color, temperature, or perspiration, with the skin co ol and dry below the level of injury. Lightly touching the skin above the level can evoke a squirming movement or physical withdrawal. Other signs of spinal cord injury include decreased anal sphincter tone and strength and absence of the superficial abdominal, anal wink, and cremasteric reflexes.

Reflexes

Deep Tendon Reflexes and the Plantar Response

Deep tendon reflexes are readily elicited in most infants and children. In infants, it is im portant to position the head in the midline when assessing reflexes, because turning the head to one side can alter reflex tone. Reflexes are graded from 0 (absent) to 4+ (markedly hyperactive), with 2+ being normal. Reflexes that are 1+ or 3+ can be normal as long as they are symmetric. Sustained clonus is always pathologic, but infants younger than 3 mo old can have 5-10 beats of clonus, and older children can have 1-2 beats of clonus, provided that it is symmetric.

The ankle jerk is ha rdest to elicit, but it can usually be obtained by passively dorsiflexing the foot and then tapping on either the Achilles tendon or the ball of the foot. The kn ee jerk is evoked by tapping the patellar tendon. If this reflex is exaggerated, extension of the knee

may b e a ccompanied b y c ontraction of t he c ontralateral a dductors (crossed adductor response). H ypoactive r eflexes g enerally r eflect lower mo tor neur on or cer ebellar d ysfunction, w hereas h yperactive reflexes a re consistent with upper motor n euron dis ease, al though acute upper motor neur on injury can result in h ypoactive or absent deep tendon reflexes. The plantar response is obtained by stimulation of the lateral aspect of the sole of the foot, beginning at the heel and extending to the base of the toes. The Babinski sign, indicating an upper motor neuron lesion, is characterized by extension of the great toe and fanning of the remaining toes. Too vigorous stimulation may produce withdrawal, which may be misinterpreted as a Babinski sign. Plantar responses have limited diagnostic utility in neo nates, because they are mediated by several competing reflexes and can be either flexor or extensor, depending on how the foot is positioned. Asymmetry of the reflexes or plantar response is a us eful lateralizing sign in infa nts and children.

Primitive Reflexes

Primitive reflexes appear and disappear at specific times during development (Table 608.2), and their absence or persistence beyond those times signifies CNS dysfunction. Although many primitive reflexes have been described, the Moro, grasp, tonic neck, and parachute reflexes are the most clinically relevant. The **Moro reflex** is elicited by supporting the infant in a s emierect position and then allowing the infant's he ad to fall backward onto the examiner's hand. A normal response consists of symmetric extension and abduction of the fingers and upper extremities, followed by flexion of the upper extremities and a n audible cr y. An asymmetric response can signify a f ractured clavicle, brachial plexus injury, or hemiparesis. Absence of the Moro reflex in a term newborn is ominous, suggesting significant dysfunction of the CNS. The **grasp** **response** is elicited by placing a finger in the open palm of each hand; by 37 wk of gestation, the reflex is strong enough that the examiner can lift the infant from the bed with gentle traction. The **tonic neck reflex** is p roduced by manually rotating the infant's head to one side and observing for the characteristic fencing posture (extension of the arm on the side to which the face is rotated and flexion of the contralateral arm). An obligatory tonic neck response, in which the infant becomes stuck in t he fencing posture, is al ways a bnormal and implies a CNS disorder. The **parachute reflex**, which occurs in slightly older infants, can be evoked by holding the infant's trunk and then suddenly lowering the infant as if he or she were falling. The arms will spontaneously extend t o break the infant's fall, m aking this reflex a prerequisite t o walking.

Coordination

Ataxia refers to a disturbance in the smooth performance of voluntary motor acts and is usually the result of cerebellar dysfunction. Lesions to the cerebellar vermis result in unsteadiness while sitting or standing (truncal ataxia). Affected patients might have a wide-based gait or may be una ble t o p erform t andem gait t esting. Lesions of t he cer ebellar hemispheres cause appendicular ataxia, which may be apparent as the patient reaches for objects and performs finger-to-nose and heel-to-shin movements. Other features of cerebellar dysfunction include errors in judging dist ance (dysmetria), ina bility t o inhibit a m uscular action (rebound), im paired p erformance of ra pid al ternating mo vements (dysdiadochokinesia), intention tremor, nystagmus, scanning dysarthria, hypotonia, and decreased deep tendon reflexes. Acute ataxia suggests an infectious or postinfectious, endocrinologic, toxic, traumatic, vascular, or psy chogenic p rocess, and chronic symptoms suggest a met abolic, neoplastic, or degenerative process.

Station and Gait

Observation of a child's station and gait is an important aspect of the neurologic examination. Normal children can stand with their feet close together wi thout swa ying; ho wever, children w ho a re un steady may sway or even fall. On gait testing, the heels should strike either side of an imaginary line, but children with poor balance tend to walk wi th their legs farther apart to create a more stable base. Tandem gait testing forces patients to have a narrow base, which highlights subtle balance difficulties.

There are a variety of abnormal gaits, many of which are associated with a specific underlying etiology. Patients with a spastic gait appear stiff-legged like a soldier. They may walk on tiptoe as a result of tightness or contractures of the Achilles tendons, and their legs may scissor as they walk. A hemiparetic gait is associated with spasticity and circumduction of the leg, as well as decreased arm swing on the affected side. Cerebellar ataxia results in a wide-bas ed, reeling gait like that of a drunk person, whereas sensory ataxia results in a wide-based steppage gait, in which the patient lifts the legs up higher than usual in the swing phase and then slaps the foot down. A myopathic, or waddling, gait is associated with hip girdle weakness. Affected children often develop a compensatory lo rdosis a nd ha ve o ther sign s o f p roximal m uscle weakness, s uch a s difficulty c limbing st airs. Dur ing ga it t esting, t he examiner might also note hypotonia or weakness of the lower extremities; extrapyramidal movements, such as dystonia or chorea; or orthopedic deformities, such as pelvic tilt, genu recurvatum, varus or valgus deformities of the knee, pes cavus (high arches) or pes planus (flat feet), and scoliosis.

GENERAL EXAMINATION

Examination of other organ systems is essential because myriad systemic diseases affect the nervous system. Dysmorphic features can indicate a genetic syndrome (see Chapter 95). Heart murmurs may be associated with rheumatic fever (Sydenham chorea), cardiac rhabdomyoma (tuberous sclerosis), cyanotic heart disease (cerebral abscess or thrombosis), and endo carditis (cer ebral vas cular o cclusion). H epatosplenomegaly can suggest an inborn error of metabolism, storage disease, HIV infection, or malignancy. Cutaneous lesions may be a feature of a neurocutaneous syndrome (see Chapter 614).

SPECIAL DIAGNOSTIC PROCEDURES Lumbar Puncture and Cerebrospinal Fluid Examination

Examination of the cerebrospinal fluid (CSF) and measurement of the pressure it creates in the subarachnoid space are essential in confirming the diagnosis of meningitis, encephalitis (autoimmune, infectious), and idiopathic intracranial hypertension (previously referred to as pseudo-tumor cerebri), and it is often helpful in assessing subarachnoid hemorrhage; dem yelinating, deg enerative, a nd co llagen vas cular dis eases; and intracranial neoplasms. Having an experienced assistant who can position, restrain, and comfort the patient is critical to the success of the procedure.

The patient should be situated in a lateral decubitus or seated position with the neck and legs flexed to enlarge the intervertebral spaces. As a rule, sick neonates should be maintained in a seated position to prevent problems with v entilation and p erfusion. Regardless of t he p osition chosen, it is im portant to make sure that the patient's shoulders and hips are straight to prevent rotating the spine.

Once the patient is situated, the physician identifies the appropriate interspace by drawing an imaginary line from the iliac crest downward perpendicular to the vertebral column. In adults, lumbar punctures are usually performed in the L3-L4 or L4-L5 interspaces. Next, the physician dons a mask, gown, and sterile gloves. The skin is thoroughly prepared with a cleansing agent, and sterile drapes are applied. The skin and underlying tissues are anesthetized by injecting a local anesthetic (e.g., 1% lido caine) at the time of the procedure or by a pplying a eu tectic mixture of lidocaine and prilocaine (EMLA) to the skin 30 min before the procedure. A 22-gauge, 1.5- to 3.0-inch, sharp, beveled spinal needle with a properly fitting stylet is introduced in the midsagittal plane and directed slightly cephalad. The physician should pause frequently, remove the stylet, and assess for CSF flow. A lthough a p op can o ccur as the needle penetrates the dura, it is more common to experience a subtle change in resistance.

Once CSF has been detected, a manometer and 3-way stopcock can be attached to the spinal needle to obtain an opening pressure. If the patient was s eated as t he spinal needle was in troduced, the patient should be moved carefully to a **lateral decubitus position** with the head and legs extended before the manometer is attached. In children between 1 and 18 yr of age, the reference range parameter for abnormally elevated opening pressure, det ermined as t he 90th p ercentile for all patients in the reference population, is 28 cm of water. The threshold for an abnormally reduced pressure in the 10th percentile is 11.5 cm of water. The most common cause of an elevated opening pressure is an agitated p atient. S edation and a h igh b ody mass i ndex c an also increase the opening pressure (Chapter 623).

Contraindications to performing a lumbar puncture include suspected mass lesion of the brain, especially in the posterior fossa or above the tentorium and causing shift of the midline; susp ected mass lesio n of the spinal cord; symptoms and signs of impending cerebral herniation in a child with probable meningitis; critical illness (on rare occasions); skin infection at the site of the lumbar puncture; and thrombocytopenia with a platelet count of $< 20 \times 10^{9}$ /L. If optic disc edema or focal findings suggest a mass lesion, a rapid CT scan of the head should be obtained before proceeding with lumbar puncture to prevent uncal or cerebellar herniation as the CSF is removed. In the absence of these findings, routine head imaging is not warranted. The physician should also be alert to clinical signs of impending herniation, including alterations in the respiratory pattern (e.g., hyperventilation, Cheyne-Stokes respirations, ataxic respirations, respiratory arrest), abnormalities of pupil size and reactivity, loss o f b rainstem r eflexes, a nd deco rticate o r decer ebrate posturing. If any of these signs are present or the child is so ill that the lumbar puncture might induce cardiorespiratory arrest, blood cultures should be drawn and supportive care, including antibiotics, should be initiated. Once the patient has stabilized, it may be possible to perform a lumbar puncture safely.

Normal CSF contains up to 5/mm³ white blood cells, and a newborn can have as many as 15/mm³. P olymorphonuclear cells a re al ways abnormal in a child, but 1-2/mm³ may be present in a normal neonate. An elevated polymorphonuclear count suggests bacterial meningitis or

the early phase of aseptic meningitis (see Chapter 621). CSF lymphocytosis ca n b e s een i n a septic, t uberculous, o r f ungal m eningitis; demyelinating dis eases; b rain o r sp inal co rd tumor; imm unologic disorders, including collagen vascular diseases; and chemical irritation (following myelogram, intrathecal methotrexate).

Normal CS F co ntains no r ed b lood cells; t hus, t heir p resence indicates a tra umatic tap or a suba rachnoid hemorrhage. Progressive clearing of t he b lood b etween t he first a nd last s amples indicates a traumatic tap. Bloody CSF should be centrifuged immediately. A clear supernatant is consistent with a bloody tap, whereas **xanthochromia** (yellow color that results from the degradation of hemoglobin) suggests a suba rachnoid hemo rrhage. Xa nthochromia may b e a bsent in b leeds < 12 hr old, particularly w hen la boratories r ely on visual inspection rather than spectroscopy. Xanthochromia can also occur in the setting of hyperbilirubinemia, carotenemia, and markedly elevated CSF protein.

The normal CSF protein is 10-40 mg/dL in a c hild and as hig h as 120 mg/dL in a neo nate. The CSF protein falls t o the normal childhood range by 3 mo of age. The CSF protein may be elevated in many processes, including infectious, immunologic, vascular, and degenerative diseases; blockage of CSF flow; as well as tumors of the brain (primary CNS tumors, systemic tumors metastatic to the CNS, infiltrative acute lymphoblastic leuk emia) and sp inal cord. W ith a tra umatic t ap, the CSF protein is increased by approximately 1 mg/dL for every 1,000 red blood cells/mm³. Elevation of CSF immunoglobulin G, which normally represents approximately 10% of the total protein, is observed in subacute sclerosing panencephalitis, in p ostinfectious encephalomyelitis, and in s ome cas es of m ultiple s clerosis. If the diagnosis of m ultiple sclerosis is susp ected, the CSF should b e t ested for the p resence of oligoclonal bands.

The CSF glucose content is approximately 60% of the blood glucose in a healthy child. To prevent a spuriously elevated blood:CSF glucose ratio in a cas e of susp ected menin gitis, it is ad visable to collect the blood glucose before the lumbar puncture when the child is relatively calm. Hypoglycorrhachia is found in association with diffuse meningeal disease, particularly bacterial and tubercular meningitis. Widespread neoplastic in volvement of t he m eninges, suba rachnoid hemo rrhage, disorders involving the glucose transporter protein type 1 (e.g., GLUT1 deficiency), fungal meningitis, and, occasionally, aseptic meningitis can produce low CSF glucose as well.

A Gram stain of the CSF is essential if there is a suspicion for bacterial meningitis; an acid-fast stain and India ink preparation can be used to assess for tuberculous and fungal meningitis, respectively. CSF is then plated on different culture media depending on the suspected pathogen. When indicated by the clinical presentation, it can also be helpful to assess for the presence of specific antigens or polymerase chain reaction studies (e.g., *Neisseria meningitidis ,Haemophilus influenzae* type b, or *Streptococcus pneumoniae*) or to obtain antibody or polymerase chain reaction studies (e.g., herpes simplex virus-1 and -2, West Nile virus, Zika, enteroviruses). In noninfectious cases, levels of CSF metabolites, such as lac tate, a mino acids, a nd eno lase, can p rovide clues t o t he underlying metabolic disease.

Neuroradiologic Procedures

Skull x-rays have limited diagnostic u tility. They can demonstrate fractures, bony defects, intracranial calcifications, or indirect evidence of increased ICP. Acutely increased ICP causes separation of the sutures, whereas chronically increased I CP is associated with erosion of the posterior clinoid processes, enlargement of the sella turcica, and increased convolutional markings.

Cranial ultrasonography is the imaging method of choice for detecting intracranial hemorrhage, periventricular leukomalacia, and hydrocephalus in infants with patent anterior fontanels. Ultrasound is less s ensitive than either cranial CT scanning or MRI for detecting hypoxic–ischemic injury, but the use of color Doppler or power Doppler sonography, both of which show changes in regional cerebral blood flow velocity, improve its sensitivity. In general, ultrasound is not a useful technique in older children, although it can be helpful intraoperatively when placing shunts, locating small tumors, and performing needle biopsies.

Cranial CT is a valuable diagnostic tool in the evaluation of many neurologic emergencies, as well as some nonemergent conditions. It is a noninvasive, rapid procedure that can usually be performed without sedation. CT s cans us e conventional x-ray techniques, meaning that they produce ionizing radiation. Because children younger than 10 yr of age are several times more sensitive to radiation than adults, it is important to consider whether imaging is actually indicated and, if it is, whether an ultrasound or MRI might be the more appropriate study. In the emergency setting, a noncontrast CT scan can demonstrate skull fractures, pneumocephalus, intracranial hemorrhages, hydrocephalus, and impending herniation. If the noncontrast scan reveals an abnormality and an MRI cannot be performed in a timely fashion, nonionic contrast should be used to highlight areas of breakdown in the blood-brain barrier (e.g., abscesses, tumors) and/or collections of abnormal blood vessels (e.g., arteriovenous malformations). CT is less useful for diagnosing acute infarcts in children, because radiographic changes might not be apparent for up to 24 hr. Some subtle signs of early (< 24hr) infarction include sulcal effacement, blurring of the gray-white junction, and the hyperdense middle cer ebral artery sign (incr eased attenuation in the middle cer ebral a rtery t hat is o ften ass ociated with t hrombosis). I n the routine setting, CT imaging can be used to demonstrate intracranial calcifications or, with the addition of 3-dimensional reformatting, to evaluate patients with craniofacial abnormalities or craniosynostosis. Although other pathologic processes may be visible on CT s can, MR is generally preferred be cause it provides a more detailed view of the anatomy without exposure the patient to ionizing radiation (Table 608.3).

Cranial CT angiography is a us eful tool for visualizing vas cular structures and is accomplished by administering a tight bolus of iodinated contrast through a large-bore intravenous catheter and then acquiring CT images as the contrast passes through the arteries.

Brain MRI is a noninvasive procedure that is well suited for detecting a variety of abnormalities, including those of the posterior fossa and spinal cord. MR scans are highly susceptible to patient motion artifact; consequently, many children younger than age 8 yr require sedation to ensure an adequate study. The need for sedation has decreased in some centers as MRI technology improves and allows for faster performance of studies, and as visual distrac tion techniques are better designed to be used by a c hild while in the MRI s canner. Because the American Academy of Pediatrics recommends that infants be kept nothing by mouth (NPO) for 4 hr or longer and older children for 6 hr or longer before deep sedation, it is often difficult to obtain an MRI on an infant or young child in the acute setting. MRI can be used to evaluate for congenital or acquired brain lesions, migrational defects, dysmyelination or dem yelination, p osttraumatic gliosis, neo plasms, cer ebral edema, and acute stroke (see Table 608.3). Paramagnetic MR contrast agents (e.g., gado linium-diethylenetriaminepentaacetic acid [D TPA]) a re efficacious in identifying areas of disruption in the blood-brain barrier, such as t hose o ccurring in p rimary a nd met astatic b rain t umors, meningitis, cerebritis, abscesses, and active demyelination. MR angiography and MR venography provide detailed images of major intracranial vasculature structures and assist in the diagnosis of conditions such as stroke, vascular malf ormations, and cerebral v enous sinus thrombosis. MR angiography is the procedure of choice for infants and young children due to the lack of ionizing radiation and contrast; however, CT angiography may be preferable in older children because it is faster and can eliminate the need for sedation; it is particularly useful for looking at blood vessels in the neck, where there is less in terference from bone artifact than in the skull-encased brain.

Functional MRI is a no ninvasive technique used to map neuronal activity during specific cognitive states and/or sensorimotor functions. Data are usually based on blood oxygenation, although they can also be based on lo cal cerebral blood volume or flow. Functional MRI is useful for presurgical lo calization of critical brain functions and has several advantages over other functional imaging techniques. Specifically, functional MRI produces high-resolution images without exposure to ionizing radiation or contrast, and it allows coregistration of functional and structural images.

Proton MR spectroscopy (MRS) is a molecular imaging technique in which the unique neurochemical profile of a preselected brain region

Table 608.3 Preferred Imaging Procedures in Neurologic Diseases HEADACHE ISCHEMIC INFARCTION OR TRANSIENT ISCHEMIC ATTACK CT/CTA (head and neck) \pm CT perfusion for patients who are unstable CT with and without contrast or MRI with and without gadolinium if a or are potential candidates for tissue plasminogen activator or other structural disorder is suspected (MRI is preferred in nonemergent situations because it does not involve ionizing radiation and acute interventions Otherwise, MRI/MRA (head and neck) with and without gadolinium provides a better view of the parenchyma) and with diffusion-weighted images HEAD TRAUMA If the examination findings localize to the anterior circulation, carotid CT without contrast initially ultrasound should be performed rather than neck CTA or MRA MRI after initial assessment and treatment if clinically indicated. Obtain an MRV if the infarct does not follow an arterial distribution

Diffusion tensor imaging and/or diffusion kurtosis sequences may be CT or MRI can detect infarcts more than 24 hr old, although MRI is useful to detect subtle white matter abnormalities generally preferred to avoid exposure to ionizing radiation

INTRAPARENCHYMAL HEMORRHAGE

CT if < 24 hr; MRI if > 24 hr

MRI and MRA to assess for underlying vascular malformation, tumor, etc.

Catheter angiography if MRA is nondiagnostic

ARTERIOVENOUS MALFORMATION

CT for acute hemorrhage; MRI and MRA with and without gadolinium as early as possible

Catheter angiography if noninvasive imaging is nondiagnostic

CEREBRAL ANEURYSM

CT without contrast for acute subarachnoid hemorrhage MRA or CTA to identify the aneurysm Catheter angiography may be necessary in some cases TCD to detect vasospasm

HYPOXIC-ISCHEMIC BRAIN INJURY

Ultrasound in infants

If ultrasound is negative or there is a discrepancy between the clinical course and the sonogram, obtain an MRI

In older children, CT if unstable; otherwise, MRI

MRS can show a lactate peak even in the absence of structural abnormalities and can be useful for prognostication purposes

METABOLIC DISORDERS

MRI, particularly T2-weighted and FLAIR images Diffusion-weighted images may be useful in distinguishing acute and chronic changes MRS, SPECT, and PET may be useful in certain disorders

HYDROCEPHALUS

Ultrasound (in infants), CT with and without contrast, or MR with and without gadolinium for diagnosis of communicating hydrocephalus MR with and without gadolinium for diagnosis of noncommunicating hydrocephalus

Ultrasound (in infants) or CT to follow ventricular size in response to treatment

CTA, computed tomographic angiography; FLAIR, fluid-attenuated inversion recovery; ICP, intracranial pressure; MRA, magnetic resonance angiography; MRS, magnetic resonance spectroscopy; MRV, magnetic resonance venography; PET, positron emission tomography; SPECT, single-photon emission computed tomography; TCD, transcranial Doppler ultrasonography.

is displayed in the form of a spectrum. Many metabolites can be detected, the most common of which are N-acetylaspartate, creatine and phosphocreatine, choline, myoinositol, and lactate. Changes in the spectral pattern of a gi ven a rea can yield c lues t o t he under lying pathology, making MRS useful in the diagnosis of inborn errors of metabolism, as well as the preoperative and posttherapeutic assessment of intracranial tumors. MRS can also detect areas of cortical dysplasia in patients with epilepsy, b ecause t hese pa tients have low N-acetylaspartate:creatine ratios. Finally, MRS may be useful in detecting hypoxic-ischemic injury in newborns in the first day of life, because the lactate peak enlarges and the N-acetylaspartate peak diminishes before MRI sequences become abnormal.

Catheter angiography is the gold standard for diagnosing vascular disorders of the CNS, such as arteriovenous malformations, aneurysms, arterial occlusions, and vasculitis. A 4-vessel study is accomplished by introducing a catheter into the femoral artery and then injecting contrast media into each of the internal carotid and vertebral arteries. Because catheter angiography is invasive and requires general anesthesia, it is

typically r eserved f or tr eatment p lanning o f endo vascular o r o pen procedures and for cases in which noninvasive imaging results are not diagnostic.

Positron emission tomography (PET) provides unique information on brain metabolism and perfusion by measuring blood flow, oxygen uptake, and/or glucose consumption. PET is a n expensive technique that is most often used in the context of epilepsy surgery programs. PET-MRI is an emerging clinical modality of particular use in epilepsy surgery evaluation and neuro-oncology. Pediatric PET-MRI is largely used in the research setting, although at least one children's hospital in the United States has been pioneering its clinical use. Single-photon emission CT using 99mTc hexamethylpropyleneamine oxime is a sensitive and inexpensive technique to study regional cerebral blood flow. Singlephoton emission CT is particularly useful in ass essing for vas culitis, herpes encephalitis, dysplastic cortex, and recurrent brain tumors. Positron emission tomography MRI is only available in a few pediatric centers in t he United States; it provides b etter r esolution and tissue definition than single-photon emission CT.

MULTIPLE SCLEROSIS MRI with and without gadolinium Obtain sagittal FLAIR images MENINGITIS OR ENCEPHALITIS CT without and with contrast before lumbar puncture if there are signs of increased ICP on examination MRI with and without gadolinium after initial assessment and treatment for patients with complicated meningitis or encephalitis

MRI with and without gadolinium. Thin slices through the mesial

temporal lobes may be helpful if a temporal focus is suspected

BRAIN ABSCESS

EPILEPSY

Interictal SPECT

BRAIN TUMOR

PET

MRS

PFT

MRI with and without gadolinium

MRI with and without gadolinium

Diffusion-weighted images and MRS can help to differentiate abscess from necrotic tumor

If the patient is unstable, CT with and without contrast followed by MRI with and without contrast when feasible

MOVEMENT DISORDERS

MRI with and without gadolinium PFT

DaTscan (SPECT scan using ioflupane iodine-123 as the contrast agent for detecting dopamine transporters in suspected parkinsonian syndromes)

Electroencephalography

An elec troencephalogram (EEG) p rovides a continuous recording of electrical ac tivity b etween r eference elec trodes p laced on the s calp. Although the genesis of the elec trical ac tivity is not certain, it likely originates f rom p ostsynaptic p otentials in t he dendr ites of cortical neurons. Even with amplification of the electrical activity, not all potentials are recorded b ecause there is a b uffering effect of the scalp, m uscles, bone, vessels, and subarachnoid fluid. EEG waves are classified according to their frequency as del ta (1-3 Hz), theta (4-7 Hz), alpha (8-12 Hz), and beta (13-20 Hz). These waves are altered by many factors, including age, level of alertness, eye closure, drugs, and disease states.

The normal waking EEG is characterized by the posterior dominant rhythm—a sinusoidal, 8- to 12-Hz rhythm that is most prominent over the o ccipital r egion in a st ate of r elaxed wak efulness with t he e yes closed. This rhythm first becomes apparent at 3-4 mo of age, and most children have achieved the adult frequency of 8-12 Hz by age 8 yr.

Normal sleep is di vided into 3 st ages of non-rapid eye movement sleep—designated N1, N2, a nd N3—a nd rapid eye movement sleep. N1 co rresponds t o dr owsiness, a nd N3 r epresents deep, r estorative, slow-wave sleep. Rapid eye movement sleep is rarely captured during a routine EEG but may be seen on an overnight recording. The American Electroencephalography S ociety G uideline a nd T echnical S tandards states t hat "sleep r ecordings should be ob tained w henever p ossible"; however, i t a ppears t hat sleep dep rivation—not sleep d uring t he EEG—is what increases the yield of the study, particularly in children with one or more clinically diagnosed seizures and in c hildren older than 3 yr of age.

EEG abnormalities can be divided into two general categories: epileptiform discharges and slowing. Epileptiform discharges are paroxysmal spikes or sharp waves, often followed by slow waves, which interrupt the background activity. They may be focal, multifocal, or generalized. Focal discharges are often associated with cerebral dysgenesis or irritative lesions, such as cysts, slow-growing tumors, or glial scar tissue; generalized discharges typically occur in children with structurally normal brains. Generalized discharges can occur as a n epilepsy trait in children who have never had a seizure and, by themselves, are not an indication for treatment. Epileptiform activity may be enhanced by activation procedures, including hyperventilation and photic stimulation.

As with epileptiform discharges, slowing can be either focal or diffuse. Focal slowing should raise a concern for an underlying functional or structural abnormality, such as an infarct, hematoma, or tumor. Diffuse slowing is the hallmark of encephalopathy and is usually secondary to a widespread disease process or toxic-metabolic insult.

Long-term video EEG monitoring provides a precise characterization of seizure types, which allows specific medical or surgical management. It facili tates mo re acc urate differentiation of ep ileptic s eizures f rom paroxysmal events that mimic epilepsy, including recurrent psychogenic seizure-like a ttacks. L ong-term EEG mo nitoring ca n als o b e us eful during medication adjustments.

Evoked Potentials

An e voked p otential is a n electrical signal r ecorded f rom the CNS following t he p resentation of a sp ecific visual, a uditory, o r s ensory stimulus. Stimulation of the visual system by a flash or patterned stimulus, such as a b lack-and-white c heckerboard, p roduces **visual evoked potentials** (VEPs), which are recorded over the occiput and averaged in a co mputer. Abnormal VEPs can result from lesions to the visual pathway anywhere from the retina to the visual cortex. Many demyelinating disorders and neurodegenerative diseases, such as Tay-Sachs, Krabbe, or Pelizaeus-Merzbacher disease, or neuronal ceroid lipofuscinoses show characteristic VEP a bnormalities. Flash VEP s can als o b e hel pful in evaluating infa nts w ho ha ve sust ained a n a noxic in jury; ho wever, detection of a n e voked p otential do es not necess arily me an that the infant will have functional vision.

Brainstem auditory evoked responses (BAERs) provide an objective measure of hearing and are particularly useful in neonates and in children who have failed, or are uncooperative with, audiometric testing. BAERs are a bnormal in ma ny neur odegenerative diseases of childhood and are an important tool in evaluating patients with suspected tumors of the cerebellopontine angle. BAERs can be helpful in assessing brainstem function in co matose patients, because the waveforms are unaffected by drugs or by the level of consciousness; however, they are not accurate in predicting neurologic recovery and outcome.

Somatosensory evoked potentials (SSEPs) are obtained by stimulating a peripheral nerve (peroneal, median) and then recording the electrical response over the cervical region and contralateral parietal somatosensory cortex. SSEPs determine the functional integrity of the dorsal columnmedial lemniscal system and are useful in monitoring spinal cord function during o perative p rocedures f or s coliosis, a ortic coa retation, a nd myelomeningocele repair. SSEPs are abnormal in many neurodegenerative disorders and are the most accurate evoked potential in the assessment of neurologic outcome following a severe CNS in sult.

Specific and General Genetic and Metabolic Testing

Children with intellectual disability or developmental delay are often evaluated with metabolic and/or genetic testing. Newborn screening study results should be rechecked before new studies are done. Specific accompanying features of the child's history and physical examination may point to a particular disorder or group of disorders, allowing for specific genetic or metabolic testing or for chromosomal studies to be fruitful. Whole-exome sequencing is often used in situations in which these studies are negative or there are no distinguishing features of the child's history or physical examination that point to a particular subgroup of diagnoses.

Bibliography is available at Expert Consult.

Chapter 609 Congenital Anomalies of the Central Nervous System

Stephen L. Kinsman and Michael V. Johnston

Central ner vous syst em (CNS) malf ormations a re gr ouped in to neural t ube def ects (NTD s) a nd ass ociated sp inal co rd malf ormations; encephaloceles; disorders of structure specification (gray matter structures, neur onal migra tion disorders, dis orders of connectivity, and commissure and tract formation); disorders of the posterior fossa, brainstem, a nd cer ebellum; dis orders of b rain gr owth a nd size; a nd disorders of skull growth and shape. Classification of these conditions into syndromic, nonsyndromic, copy number variations, and single-gene etiologies is also important. These disorders can be isolated findings or a consequence of environmental exposures. Elucidation of single-gene and copy number variations (deletions) causes has outpaced our understanding of the epigenetic and environmental mechanisms that cause these malformations.

These disorders are heterogeneous in their presentation. Common presentations and clinical problems include disorders of head size and/ or shape; hydrocephalus; fetal ul trasonographic brain a bnormalities; neonatal encephalopathy and seizures; developmental delay, cognitive impairment, and intellectual disability; hypotonia, motor impairment, and cerebral palsy; seizures, epilepsy, and drug-resistant epilepsy; cranial nerve dysfunction; and spinal cord dysfunction.

Bibliography is available at Expert Consult.